## CASE REPORT

# Unilateral Hypoplasia of Venous System of Brain; A Contraindication to the Ligation of Internal Jugular Vein in the Treatment of Venous Pulsatile Tinnitus

## Devrim Bektas, Refik Caylan

Associate Professor of Otolaryngology, KTU Medical School, Trabzon, TURKEY, (DB)
Professor of Otolaryngology, Department of Otolaryngology, Ankara Etlik İhtisas Hospital, Ankara, TURKEY, (RC)

Pulsatile tinnitus of venous origin is a relatively rare diagnosis. When it originates from turbulent flow within the transverse-sigmoid-jugular system, the surgeons are often tend to block tinnitus creating venous flow. In the presence of a contralateral underdeveloped venous system surgery, internal jugular vein ligation may lead to fatal consequences. We report a 30-year-old female patient with venous pulsatile tinnitus and contralateral hypoplastic venous system of the brain. In the planning of any surgical method having a major interference with the venous blood flow of the brain, the surgeon should make necessary measures to insure an adequate contralateral venous system.

Submitted: 18 October 2009

Revised: 7 December 2009

Accepted: 17 December 2009

#### Introduction

Pulsatile tinnitus (PT) is a relatively infrequent diagnosis in otolaryngology practice. In most cases it originates from vascular structures within the head and neck area. According to its origin it is classified either as arterial or venous. Venous PT usually can be diagnosed by reduction or cessation of symptoms by internal jugular vein (IJV) compression.[1] Most common encountered venous etiologies of PT are; pseudotumor cerebri syndrome<sup>[2]</sup>, jugular bulb abnormalities<sup>[3]</sup>, hydrocephalus associated with the stenosis of the sylvian duct<sup>[4]</sup>, Arnold-Chiari malformation<sup>[4]</sup>, abnormal condylar and mastoid emissary veins<sup>[5,6]</sup>, narrowing of the transverse dural venous sinus<sup>[3]</sup>, and idiopathic tinnitus (Venous hum tinnitus)<sup>[2,7]</sup>. Most of the defined treatments for venous PT in the literature include impeding the turbulent blood flow causing noise detectable from the ear. [8-10]

In cases which the noise becomes untolerable, ligature of the IJV is the most common used treatment. Development of contralateral tinnitus or recurrence of tinnitus are not the worst scenarios when the

treatment choice is blockage of venous flow of the tinnitus creating side. If the affected side is the only major route for brain's venous drainage such as in a case with contralateral hypoplasic or atresic transverse-sigmoid-jugular venous system surgery could have fatal consequences.

We report a venous PT in a 30-year-old female patient with an emphasis on the necessity of meticulous investigation of the origin of venous PT before committing an IJV ligation for cure.

## **Case Report**

A 30-year-old female patient presented with a complaint of left-side tinnitus deteriorated in the previous months. Tinnitus had a roaring and crescendo-decrescendo character. The noise especially increased when the patient's head was turned to the right and decreased when the head was turned to the left. On physical examination the patient stated the disappearance of tinnitus on gentle palpation of the left IJV area. On otoscopic examination TM was noted as normal. Auscultation of left mastoid area revealed a humming sound, therefore indicating a jugular bulb

#### Corresponding address:

Devrim Bektas KTU Tip Fak. KBB Servisi Trabzon, TURKEY Phone: 90-533-477-53-73; Fax: 90-462-3258324 E-mail: devrimbektas@yahoo.com

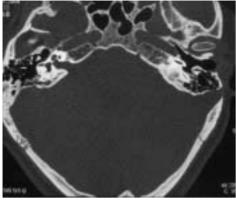

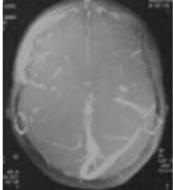

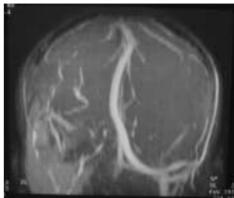

Figure 1. Axial CT image demonstrates laterally placed left sigmoid sinus (tinnitus side) with dehiscent outer mastoid cortex and an underdeveloped sigmoid sinus groove on right mastoid inner cortex (hypoplasic side)

**Figure 1.** Axial CT image demonstrates laterally **Figures 2-3.** Venografic MRI demonstrates hypoplasia of the anterior half of superior placed left sigmoid sinus (tinnitus side) with sagittal sinus, right transverse-sigmoid sinus junction and right internal jugular vein

originated venous PT. Pure tone audiogram demonstrated a 33 dB mixt hearing loss in the left ear. Computerized tomographic (CT) and Magnetic resonance imaging (MRI) studies were performed. On CT the patient had a dominant and laterally placed left sigmoid sinus with a dehiscent outer mastoid cortex. On MRI cisterna magna was dilated with deep brain sulci and hydrocephalitic appearance. MRA was warranted, and the arterial system was found normal with no stenosis/ occlusion findings. Due to these findings flow quantification MRI and venografic MRIs were additionally obtained. Flow quantification MRI demonstrated apparent dilatation in all ventricular systems with increased BOS dynamics. On venografic MRI hypoplasia of the anterior half of superior sagittal sinus, right transverse-sigmoid sinus junction and right internal jugular vein were detected. Due to this gross pathology of the venous system, no surgical intervention was considered.

#### **Discussion**

Venous originated PT is a rare finding. When suspected, a gentle compression of IJV leading to disappearance of symptoms generally confirms the diagnosis. CT is generally helpful in the differential diagnosis of venous lesions such as dominant jugular bulb, laterally placed sigmoid sinus and otoscopically visible intratympanic mass. If a bony destruction in jugular foramen is detected in MRI, contrast-enhanced

CT is warranted to exclude a glomus jugulare tumour. MRV is useful in demonstration of the anatomy of dural sinuses.<sup>[13]</sup>

Vascular PT generally originates from disturbance in the laminar blood flow either by increased flow or lumen stenosis. [8,14,15] Since venous PT is usually due to an increased flow within the transverse-sigmoidjugular venous system, treatment choices usually include unilateral interference of brain's venous drainage. [16] Treatment options of the venous PT include mastoidectomy (when filled mastoid cells were the reason for increased transmission of sound from venous blood flow to the ear)[8], ligation of the IJV<sup>[7,10]</sup> endovascular coil obliteration of diverticulum of sigmoid sinus<sup>[9]</sup>, transmastoid reconstruction of sigmoid sinus (to provide a smooth reconstructed wall to eliminate venous turbulence in the presence of sigmoid sinus diverticulum)[17] and diverting high jugular bulbus via a retrosigmoid infralabtyrinthine or subfacial approach[18,19].

When a treatment option which is going to have a major interference with the venous blood flow of the brain is selected, the surgeon should rule out an ineffective contralateral venous system due to hypoplastic or even atresic dural sinuses. Disturbance in the hemodynamics of brain circulation could lead to acute pseudotumor cerebri and other disturbing neurologic conditions such as progressive visual

loss.<sup>[16]</sup> The authors of this case believe that this is an understated notion in the literature which surgeons should be beware of.

### References

- 1. Sismanis A, Smoker WR. Pulsatile tinnitus: recent advances in diagnosis. Laryngoscope. 1994 Jun; 104(6 Pt 1):681-688.
- 2. Sismanis A. Pulsatile tinnitus. Otolaryngol Clin North Am. 2003 Apr; 36(2):389-402, viii.
- 3. Russell EJ, De Michaelis BJ, Wiet R, Meyer J. Objective Pulse-Synchronous "Essential" Tinnitus due to Narrowing of the Transverse Dural Venous Sinus. Int Tinnitus J. 1995; 1(2):127-137.
- 4. Wiggs WJ, Jr., Sismanis A, Laine FJ. Pulsatile tinnitus associated with congenital central nervous system malformations. Am J Otol. 1996 Mar; 17(2):241-244.
- 5. Lambert PR, Cantrell RW. Objective tinnitus in association with an abnormal posterior condylar emissary vein. Am J Otol. 1986 May; 7(3):204-207.
- 6. Forte V, Turner A, Liu P. Objective tinnitus associated with abnormal mastoid emissary vein. J Otolaryngol. 1989 Aug; 18(5):232-235.
- 7. Chandler JR. Diagnosis and cure of venous hum tinnitus. Laryngoscope. 1983 Jul;93(7):892-895.
- 8. Duvillard C, Ballester M, Redon E, Romanet P. Pulsatile tinnitus cured by mastoidectomy. Ann Otol Rhinol Laryngol. 2004 Sep;113(9):730-733.
- 9. Sanchez TG, Murao M, de Medeiros IR, et al. A new therapeutic procedure for treatment of objective venous pulsatile tinnitus. Int Tinnitus J. 2002;8(1):54-57.
- 10. Nehru VI, al Khaboori MJ, Kishore K. Ligation of the internal jugular vein in venous hum tinnitus. J Laryngol Otol. 1993 Nov; 107(11):1037-1038.

- 11. Buckwalter JA, Sasaki CT, Virapongse C, Kier EL, Bauman N. Pulsatile tinnitus arising from jugular megabulb deformity: a treatment rationale. Laryngoscope. 1983 Dec;93(12):1534-1539.
- 12. George B, Reizine D, Laurian C, Riche MC, Merland JJ. Tinnitus of venous origin. Surgical treatment by the ligation of the jugular vein and lateral sinus jugular vein anastomosis. J Neuroradiol. 1983; 10(1):23-30.
- 13. Head and Neck Imaging. 4th ed, by Som, P, Curtin HD ed. St. Louis, Missouri: Mosby; 2003.
- 14. Bektas D, Caylan R. Non-pulsatile subjective tinnitus without hearing loss may be caused by undetectable sounds originating from venous system of the brain. Med Hypotheses. 2008 Aug; 71(2):245-248.
- 15. Sismanis A. Pulsatile tinnitus. A 15-year experience. Am J Otol. 1998 Jul; 19(4):472-477.
- 16. Jackler RK, Brackmann DE, Sismanis A. A warning on venous ligation for pulsatile tinnitus. Otol Neurotol. 2001 May; 22(3):427-428.
- 17. Otto KJ, Hudgins PA, Abdelkafy W, Mattox DE. Sigmoid sinus diverticulum: a new surgical approach to the correction of pulsatile tinnitus. Otol Neurotol. 2007 Jan; 28(1):48-53.
- 18. Magnan J, Deveze A, Myazaki H, Canani FB. Cerebellopontine angle surgery by retrosigmoid approach: Our experience in the elderly population. Mediterr J Otol. 2005; 1(1):1-7.
- 19. Couloigner V, Grayeli AB, Bouccara D, Julien N, Sterkers O. Surgical treatment of the high jugular bulb in patients with Meniere's disease and pulsatile tinnitus. Eur Arch Otorhinolaryngol. 1999; 256(5):224-229.